

[Abstract:0289][EP-101][Diğer]

Blastik Plazmasitoid Dendritik Hücreli Neoplazi: Nadir Bir Olgu Sunumu

Sedat Biter, İsmail Oğuz Kara

Çukurova Üniversitesi Tıp Fakültesi, Tıbbi Onkoloji Ana Bilim Dalı, Adana

Anahtar Kelimeler: cilt lenfoma, dendritik neoplazi, hypercvad

CİLT BİYOPSİ PATOLOJİ



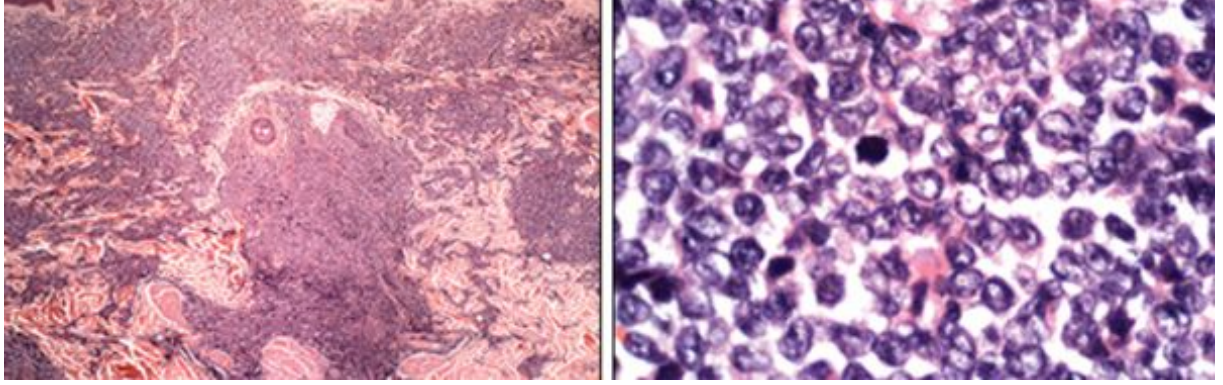

HYPER CVAD A KEMOTERAPİSİ 2. HAFTA



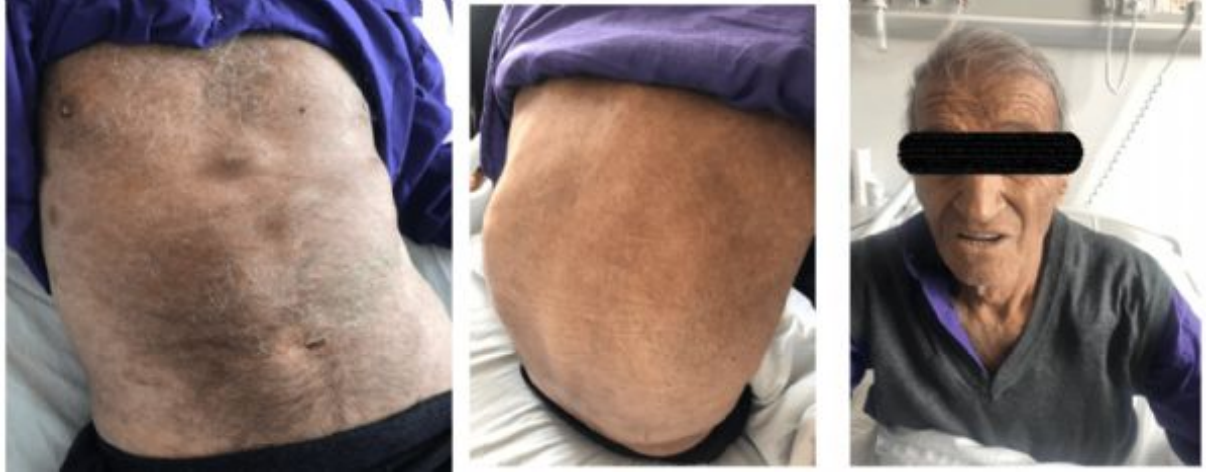

KEMİK İLİĞİ BİYOPSİ



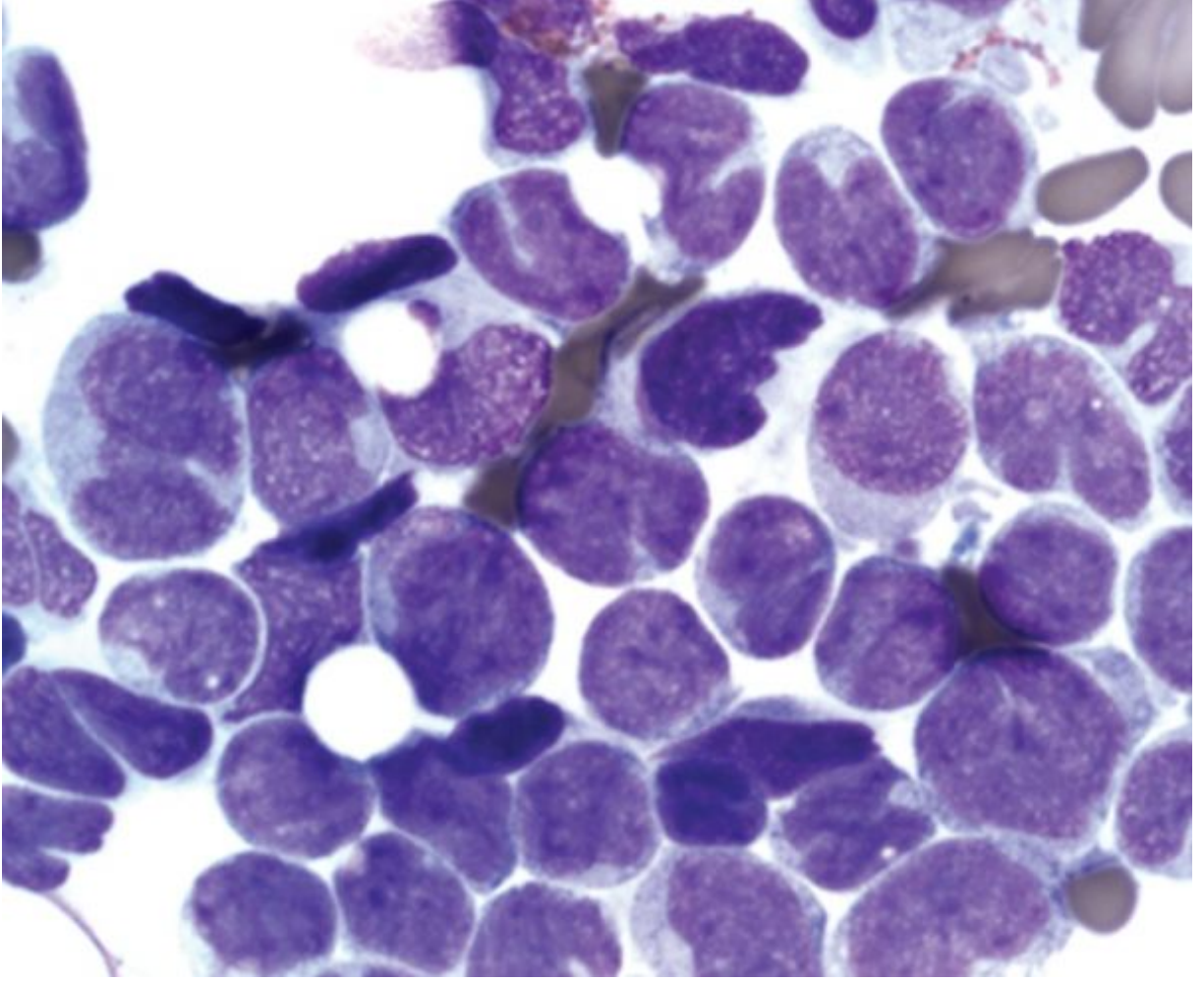

TEDAVİ ÖNCESİ CİLT LEZYONLARI

